

1/3

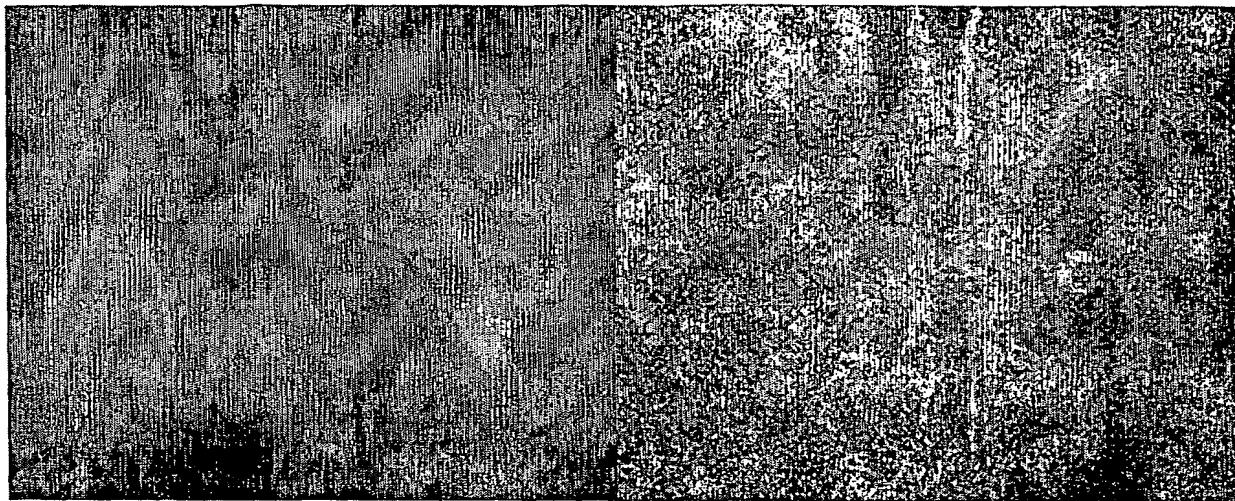

Figure 1 Superficial BCC with the Z image on the right showing no dermal involvement

5

Figure 2 Invasive BCC with the Z image on the right showing marked dermal involvement

10

BEST AVAILABLE COPY

2/3

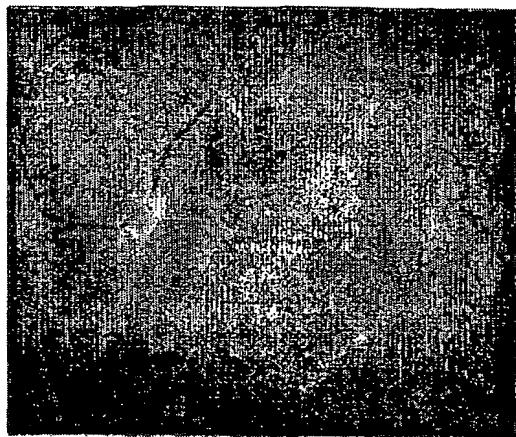

Figure 3 Collagen disruption showing in the Z value computed at shorter
5 wavelengths

BEST AVAILABLE COPY

3/3

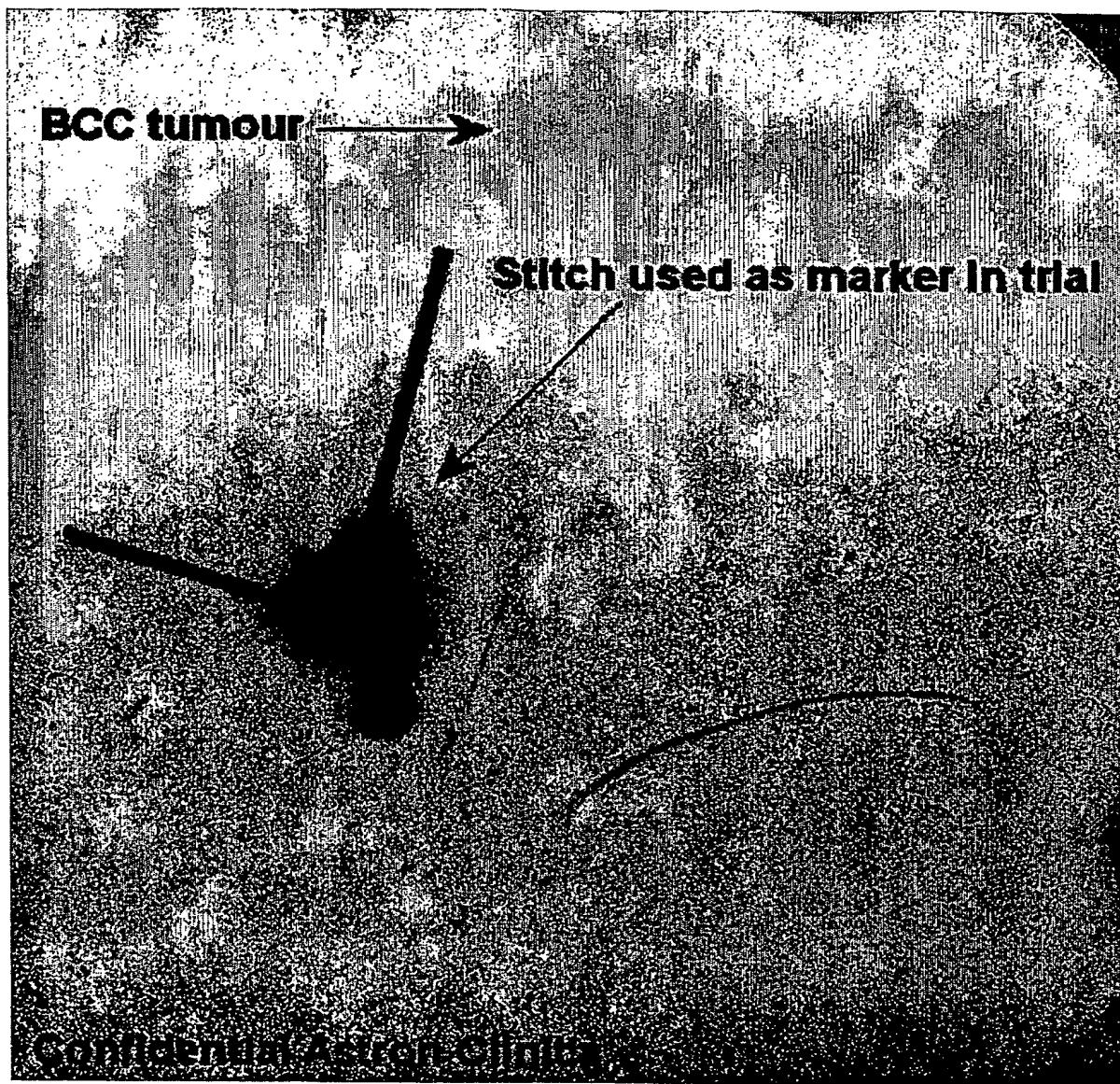

Figure 4

BEST AVAILABLE COPY